

Med-Actil

Polyactil On Livestock

This is an acute wound on a mare. It was resolved in 4 months, inside the stable and without antibiotics. Wounds in horses are extremely difficult to heal and specially in limbs.

1



July 23, 2006

2



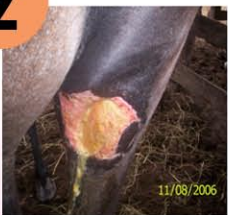

August 2006

3



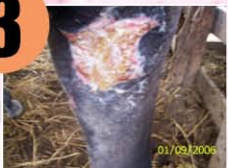

September 2006

4



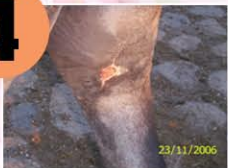

November 2006

5



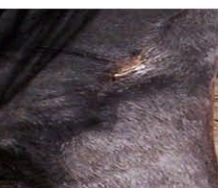

January 2007

6



March 2007

Complete skin
and hair regrowth
in 6 months!