

Med-Actil

This series was a venous thrombosis
(time frame approximately 6 months).



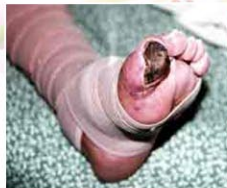

BEFORE



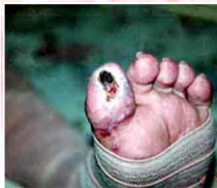

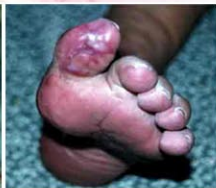

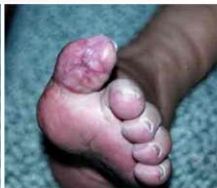

AFTER